



E1

BEST AVAILABLE COPY



E2

BACK OF EAR LESION  
BASAL CELL  
APR AGE 69



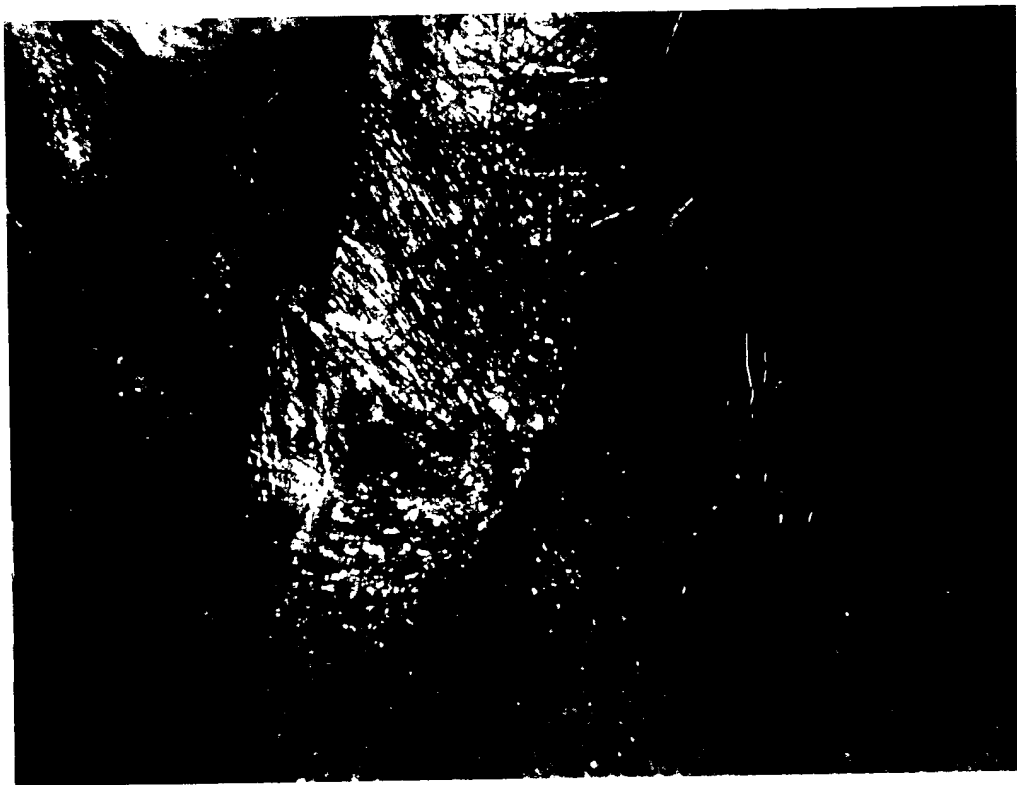

E3

BEST AVAILABLE COPY